

Acquired von Willebrand Syndrome and Chronic Anaemia: A Different Diagnostic Approach

Nuno Zarcos Palma, Mariana da Cruz, Gisela Evaristo Vasconcelos, Vítor Fagundes, Lindora Pires, Mari Mesquita Serviço de Medicina Interna, Centro Hospitalar Tâmega e Sousa, Penafiel, Portugal

Doi: 10.12890/2019_001137 - European Journal of Case Reports in Internal Medicine - © EFIM 2019

Received: 30/04/2019 Accepted: 08/05/2019 Published: 10/06/2019

How to cite this article: Zarcos Palma N, da Cruz M, Vasconcelos GE, Fagunes V, Pires L, Mesquita M. Acquired von willebrand syndrome and chronic anaemia: a different diagnostic approach. *EJCRIM* 2019;6: doi:10.12890/2019_001137.

Conflicts of Interests: The Authors declare there are no competing interests. This article is licensed under a Commons Attribution Non-Commercial 4.0 License

ABSTRACT

Heyde's syndrome is a form of acquired von Willebrand syndrome that consists of bleeding from intestinal angiodysplasia in the presence of aortic stenosis (AS). An association with obstructive hypertrophic cardiomyopathy, rather than AS, by a similar mechanism has also been described. We report the case of a 78-year-old woman with chronic anaemia and hypertrophic obstructive cardiomyopathy in whom intestinal angiodysplasia with active bleeding was identified by an unconventional method. In this case, the authors describe a different approach to reach the correct diagnosis.

LEARNING POINTS

- In patients with anaemia due to gastrointestinal bleeding, a high level of suspicion is crucial to identify the haemorrhagic focus.
- Intestinal angiodysplasia is associated with acquired von Willebrand syndrome.
- Acquired von Willebrand syndrome secondary to hypertrophic obstructive cardiomyopathy occurs by the same mechanism of aortic stenosis.

KEYWORDS

Heyde's syndrome, hypertrophic obstructive cardiomyopathy, acquired von Willebrand syndrome, angiodysplasia, anemia

CASE REPORT

A 78-year-old woman with a history of hypertrophic obstructive cardiomyopathy causing heart failure (New York Heart Association (NYHA) class II) and chronic anaemia diagnosed 3 years previously, presented to the emergency department with a 2-week history of asthenia with progressive worsening and melena.

She had two previous hospitalizations for symptomatic anaemia, requiring red blood cell transfusion. The aetiological study previously performed included upper and lower endoscopies and video capsule endoscopy, but an acute haemorrhagic focus was not identified.

The patient also had a previous medical history of chronic obstructive pulmonary disease (GOLD 1) associated with smoking. In addition, she was chronically medicated with esomeprazole 40 mg per day, lisinopril 20 mg per day, furosemide 20 mg per day, ferrous sulphate 525 mg per day, salmeterol/fluticasone 25/50 µg twice a day and tiotropium bromide 2.5 µg per day.

At admission, she was prostrate with pale and dehydrated skin and mucous membranes. Hypotension (blood pressure 95/54 mmHg) and tachycardia (heart rate 101 bpm) were observed. Cardiac auscultation revealed a systolic murmur with an aortic focus, grade III/VI.

Laboratory tests (*Table 1*) demonstrated severe normocytic hypochromic anaemia, and a non-obstructive, non-oliguric acute kidney injury (AKIN 2) with an estimated glomerular filtration rate (eGFR) by the Modification of Diet in Renal Disease (MDRD) equation of 27.17 ml/min/1.73 m². An abnormal coagulation test was also observed, with a prolonged activated prothrombin time (aPTT) but without any coagulation factor deficit.



Parameters	Value	Reference	Transferrin	233 mg/dl	192-382
Blood count	1.32×106/µl	3.50-5.50	TSAT	5%	20-50
Haemoglobin	3.5 g/dl	12.0-15.0	Folic acid	8.4 ng/ml	3.1-19.9
Haematocrit	11.7%	36.0-48.0	B12 vitamin	104 pg/ml	180-914
MCV	88.6 fl	79.0-98.0	LDH	365 IU/I	266-500
МСН	26.5 pg	25.0-35.0	BNP	332 pg/ml	<100
МСНС	29.5 g/dl	30.0-36.0	ТР	11.6 seg.	11.6
Reticulocytes	15.8%	-	aPTT	42.4 seg.	29.2
Reticulocyte index	1.45	0.5-2.5	INR	1	-
Blood smear	Anisocytosis, polychrophilia, dacryocytes, target cells		F VIII	126.6%	50-150
			FXI	118.1%	65-150
Urea	132 mg/dl	10-50	FIX	111.2%	65-150
Creatinine	1.9 mg/dl	<1.1	FXII	80.7%	50-150
Iron	16 µg/dl	49-151	von Willebrand	158.1%	42-140.8
Ferritin	7 ng/ml	11-307	antigen	10011/0	12 11010
TIFC	327 µg/dl	250-410	Ristocetin cofactor	123.4%	40.3-125.9

Table 1. Laboratory tests

An upper endoscopy was performed but again no haemorrhage was identified above the D3–D4 portion of the duodenum. However, despite the previous normal endoscopic results, a high clinical suspicion of active gastrointestinal bleeding persisted so it was decided to perform technetium-labelled erythrocyte scintigraphy. The results showed a low-output, active haemorrhage in the jejunum. After confirmation of active bleeding, a double-balloon enteroscopy was performed to treat the two angiodysplasias found in the jejunum with argon plasma laser coagulation.

Transthoracic echocardiography confirmed the previous finding of hypertrophic obstructive cardiomyopathy with asymmetric left ventricular hypertrophy with septal predominance and a maximum thickness of 21 mm, systolic anterior motion (SAM) of the mitral valve, and obstruction of the left ventricular outflow tract (LVOT) (*Fig.* 1) with a maximum gradient of 144 mmHg at this level (dynamic obstruction pattern) (*Fig.* 2). Brain natriuretic peptide (BNP) was 332 pg/ml. Electrocardiography revealed sinus rhythm, 101 heart beats per minute and Sokolov–Lyon criteria for left ventricular hypertrophy.

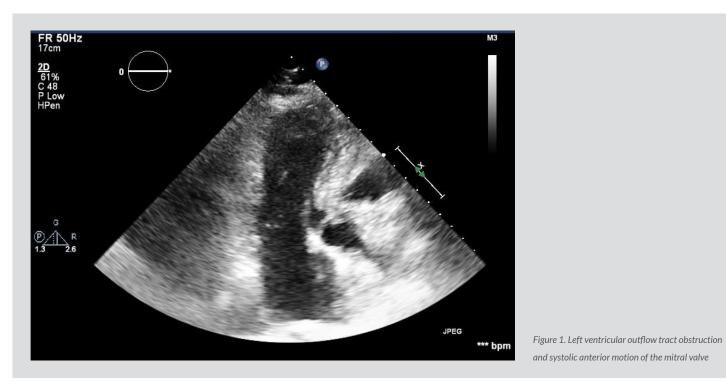



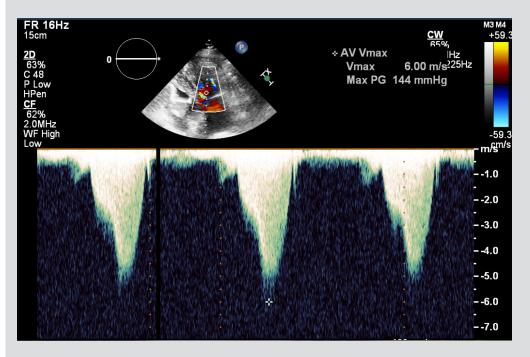

Figure 2. LV-AO gradient of 144 mmHg denoting left ventricular outflow tract obstruction

As a result, gastrointestinal bleeding in the context of angiodysplasia associated with cardiovascular disease induced by acquired von Willebrand syndrome (aVWS) was diagnosed. The patient achieved haemodynamic stability after red blood cell transfusion and isotonic saline fluid administration. The iron deficiency was treated with ferric carboxymaltose and the vitamin B12 deficiency with cyanocobalamin. At discharge, the blood count was stable with Hb of 10.7 g/dl. The patient also continued the beta-blocker started and titrated during hospitalization. The patient will be followed up in the cardiology department.

DISCUSSION

Anaemia is a common diagnosis in clinical practice but is difficult to evaluate as several conditions may be contributing simultaneously. The most frequent cause of anaemia is blood loss, but sometimes the bleeding source is not evident so the anamnesis is crucial for deciding which investigations should be performed.

Heyde's syndrome is a form of aVWS that consists of bleeding from intestinal angiodysplasia in the presence of aortic stenosis (AS) and was first described by Edward Heyde in 1958. Shimizu et al. reported acquired von Willebrand factor deficiency in a patient with hypertrophic obstructive cardiomyopathy (HOCM) caused by the same mechanism as in $AS^{[1-5]}$.

The mechanism reducing von Willebrand factor (VWF) activity can be immune or non-immune. Various cardiovascular diseases, such as, HOCM, paravalvular leak after mitral valve replacement and several congenital structural diseases, as well as mechanical circulatory support systems, generate excessively high shear stress in the bloodstream. In areas of high turbulence, the VWF multimers become unfolded and elongated by the shear stress, becoming susceptible to cleavage by ADAMTS13. Several proteases, including ADAMTS13, cleave VWF when cleavage points are exposed. This cleavage results in a reduction in size and in haemostatic competence^[6–8].

Given the association between aVWS and some medical conditions, patients with symptoms of bleeding and any of the above diseases should raise suspicion of aVWS. The bleeding from gastrointestinal angiodysplasia commonly seen in Heyde's syndrome patients is caused by the increased angiogenesis observed in aVWS. Although a causal association between reduced VWF and increased angiogenesis remains to be demonstrated, VWF is thought to suppress angiogenesis^[7-10].

Laboratory tests in aVWS may reveal prolongation of aPTT due to low factor VIII. Laboratory assessment of VWF level, factor VIII and ristocetin cofactor activity is appropriate. It is also important to check the VWF multimers, which are decreased in aVWS, although this assay is not readily available and so was not used in our particular case^[7,8].

Our patient had a previous diagnosis of HOCM, prolonged APTT with normal coagulation factors and evidence of chronic blood loss. Although extensive diagnostic investigations had been performed previously, all had failed to identify the location of haemorrhage with severe consequences for the patient.



The bleeding was accurately located by a diagnostic method not used in the first sets of investigation – a technetium 99m-labeled red blood cell scan. Used since the 1970s, it is known to have high false positive and high false negative rates in patients with acute gastrointestinal bleeding. However, a different approach to the problem, through a complementary diagnostic examination not so well validated in the literature, allowed the correct diagnosis to be made quickly, allowing targeted treatment and a clear gain in quality of life.

CONCLUSION

Although rarely, HOCM is one of the cardiovascular diseases associated with aVWS.

In our patient, the high clinical suspicion and investigative persistence allowed the intestinal haemorrhage to be confirmed as the cause of anaemia. The systematic approach was fundamental for correct treatment and led to the connection between the pathologies being made. The use of an uncommon diagnostic scintigraphy performed with 99mTC-labeled autologous erythrocytes allowed the correct diagnosis to be made when endoscopy did not.

REFERENCES

- 1. Heyde EC. Gastrointestinal bleeding in aortic stenosis. *N Engl J Med* 1958;**259**:196.
- 2. Loscalzo J. From clinical observation to mechanism Heyde's syndrome. N Engl J Med 2012;367;1954–1956.
- 3. Shimizu M, Masai H, Miwa Y. Occult gastrointestinal bleeding due to acquired von Willebrand syndrome in a patient with hyper-trophic obstructive cardiomyopathy. Intern Med 2007;46:481–485.
- 4. Vincentelli A, Susen S, Le Tourneau T, Six I, Fabre O, Juthier F, et al. Acquired von Willebrand syndrome in aortic stenosis. N Engl J Med 2003;349:343-349.
- 5. Maron BJ. Clinical course and management of hypertrophic cardiomyopathy. *N Engl J Med* 2018;**379**:655–668.
- 6. Warkentin TE, Moore JC, Morgan DG. Aortic stenosis and bleeding gastrointestinal angiodysplasia: is acquired von Willebrand's disease the link? Lancet 1992;340:35–37.
- 7. Blackshear JL, Schaff HV, Ommen SR, et al. Hypertrophic obstructive cardiomyopathy, bleeding history, and acquired von Willebrand syndrome: response to septal myectomy. *Mayo Clin Proc* 2011;86:219.
- Gill JC, Wilson AD, Endres-Brooks J, Montgomery RR. Loss of the largest von Willebrand factor multimers from the plasma of patients with congenital cardiac defects. Blood 1986:67:758.
- 9. Starke RD, Ferraro F, Paschalaki KE, et al. Endothelial von Willebrand factor regulates angiogenesis. Blood 2011;117:1071.
- Tamura T, Horiuchi H, Imai M, et al. Unexpectedly high prevalence of acquired von Willebrand syndrome in patients with severe aortic stenosis as evaluated with a novel large multimer index. J Atheroscler Thromb 2015;22:1115.